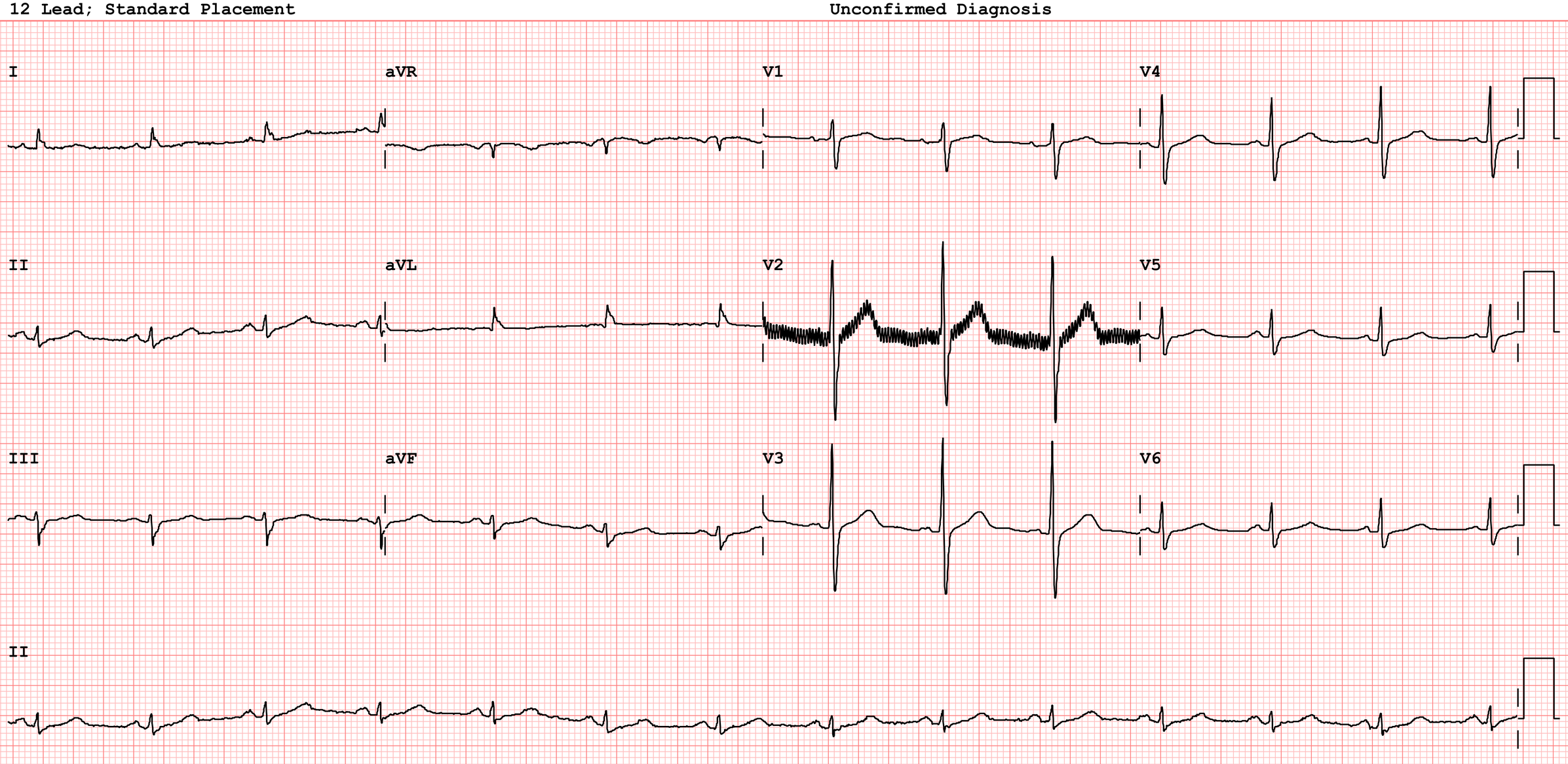
ACHA VEERESH BABU 05/11/2021 18:43:13

65 Years Male SRINIVASA HEART CENTRE,HNK,WGL.

Rate	81	. SINUS RHYTHM	normal P axis, V-rate 50- 99
RR	741	. BORDERLINE LEFT AXIS DEVIATION	QRS axis (-15,-29)
PR	141	. LOW VOLTAGE, EXTREMITY LEADS	all extremity leads <0.5mV
QRSD	91	. ABNORMAL R-WAVE PROGRESSION, EARLY TRANSITION	QRS area>0 in V2
QT	370	. ARTIFACT IN LEAD(S) I,V2	
QTcB	430		
QTcF	409		
--AXIS--			
P	60		
QRS	-19		
T	63		

- BORDERLINE ECG -

12 Lead; Standard Placement Unconfirmed Diagnosis



Device: Speed: 25 mm/sec Limb: 10 mm/mV Chest: 10.0 mm/mV F 60~ 0.15-150 Hz 100B CL P?